



Patient name	Mrs. JENITHA.M	Age/Sex	39 Years / Female
Patient ID	USG/1516024767	Visit no	1
Referred by	Dr. CYNTHIA ALEXANDER , MD, DGO.	Visit date	09/11/2016

OBS- FIRST TRIMESTER SCAN REPORT

Real time B- mode ultrasonography of gravid uterus done.
Route:Transabdominal
LMP:01.10.2016 GA(LMP):5 WEEKS 4 DAYS
Single intrauterine gestation

Maternal

Enlarged gravid uterus measures 123 x 72 x 63 mm.
Few fibroids noted in the uterus, largest measuring ~ 37 x 21 mm in posterior wall
A regular gestational sac noted.
Mean sac diameter measures 13.2 mm which corresponds to < 5 weeks .
Yolk sac seen / fetal pole not seen .
Right ovary measures 46 x 35 mm.
Left ovary measures 33 x 16 mm.
Both ovaries appear normal in echotexture.
No free fluid in cul - de- sac.
Cervix measures ~ 41.1 mm.

IMPRESSION:

* Early intrauterine gestation corresponding to < 5 weeks.

* Uterine fibroids.

--Suggested follow up after 2 - 3 weeks to assess fetal viability.


DR. SUSHMA
(Resident radiologist).

DR. R. EMMANUEL, M.D. R.D., M.B.A. (TM),
FELLOW IN ONCO RADIOLOGY
9841049507



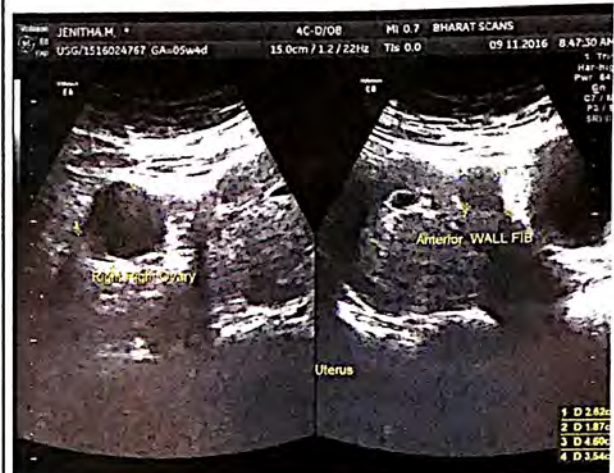

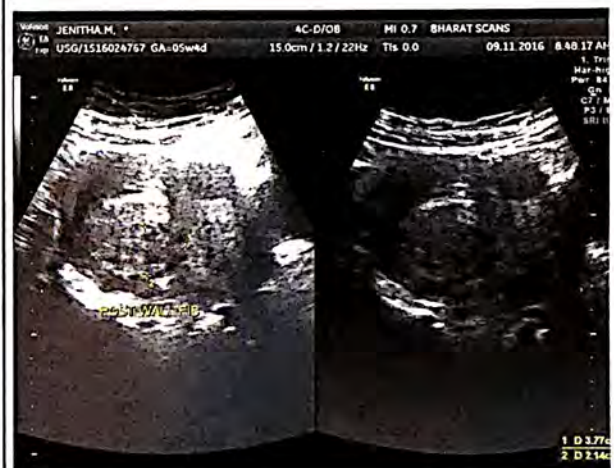

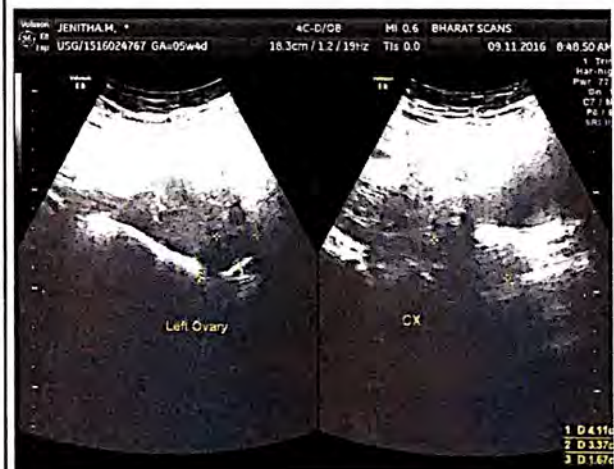

Quality is our Image

Corp. off: **ROYAPETTAH**
197, Peters Road,
Royapettah, Chennai - 14.
98414 79700, 98410 97778
Ph : 044-45 555 555

ANNA NAGAR
AB-1 2nd Avenue,
Anna Nagar, Chennai - 40.
Ph : 044-44 100 100
98410 59900

NANGANALLUR
19, Medavakkam Main Road,
Vanuvampet, Chennai - 91.
Ph : 044-44 700 700
95510 71777

TAMBARAM
105, Mudichur Road,
West Tambaram, Chennai - 45.
Ph : 044-44 900 900
98419 49507

ASHOK NAGAR
84, 1st Avenue,
Chennai - 83.
Ph : 044-44 200 200
98410 46663

TIRUNELVELI
110, North Bye Pass Road,
Vannarpetai, Tirunelveli - 03.
Ph : 0462 - 40 40000
72990 70008

Patient name	Mrs. JENITHA.M	Age/Sex	39 Years / Female
Patient ID	USG/1516024767	Visit no	1
Referred by	Dr. CYNTHIA ALEXANDER , MD, DGO.	Visit date	09/11/2016



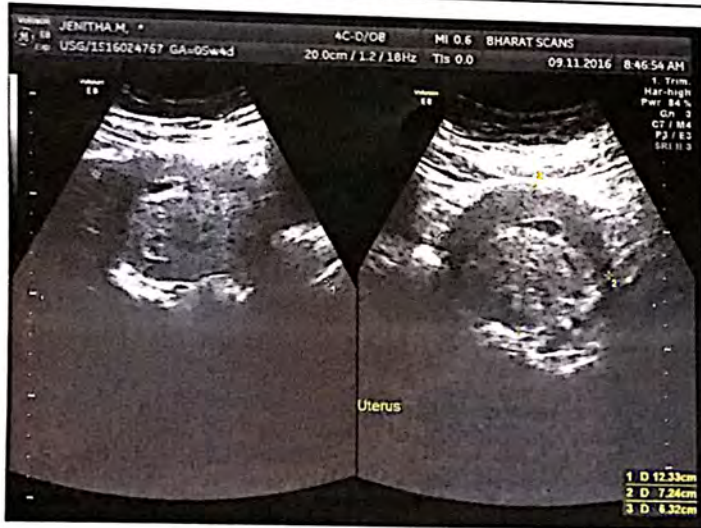

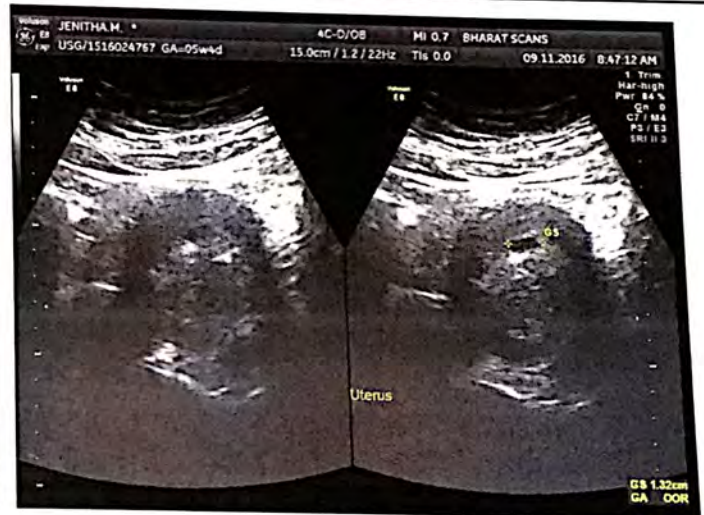

Dr. Cynthia Alexander, M.D., D.G.O.

Former Director and Superintendent, Institute of Obstetrics and Gynaecology

Govt. Hospital for Women and Children, Chennai - 600 008

and

Prof. & Head of the Department of Obstetrics and Gynaecology

Madras Medical College, Chennai - 600 003

Date 8/11/2016

Tenitha 39 yrs

Para II

4 TND

1 gmu;

LMP Oct 1st 2016.

31.
8
39

Dating Scan



**Padma Clinic &
Nursing Home**
ISO 9001 - 2008 CERTIFIED

Old # 753, New # 432, Poonamallee High Road,
Kilpauk, Chennai - 600 010.
Ph: 2641 3445, 2641 3446. Fax : 044- 2642 6766.
Email : padmaclinic2010@gmail.com

9/11/2016.

- ① Xray Chest PA
- ② ECG
- ③ BS - 2 p.p.
- ④ Bth %



**Padma Clinic &
Nursing Home**
ISO 9001 - 2008 CERTIFIED

Old # 753, New # 432, Poonamallee High Road,
Kilpauk, Chennai - 600 010.
Ph: 2641 3445, 2641 3446. Fax : 044- 2642 6766.
Email : padmaclinic2010@gmail.com

98402 2615-9
9-10 Apr.

Theatre..
Anesthesia 5000.
Dr. Navell 5000
Tutor 5000

Room Rent



**Padma Clinic &
Nursing Home**
ISO 9001 - 2008 CERTIFIED

Old # 753, New # 432, Poonamallee High Road,
Kilpauk, Chennai - 600 010.
Ph: 2641 3445, 2641 3446. Fax : 044- 2642 6766.
Email : padmaclinic2010@gmail.com

9/11/2016

Jenita

Admit for HTP
to Lap Str.

on 14/11/2016 at.

2PM

Liquids only
till 12 Noon.

Regina

**BHARAT SCANS**

Innovation at work

REG DATE: 10/11/2016 08:41
SAM DATE: 10/11/2016 08:45SAM RCVD: 10/11/2016 11:02
AUTH TIME 10/11/2016 10/1LAB NO **1516024817** PERM NO : 832993
NAME : **MRS. JENITHA. M**
AGE /SEX : 39 Years / FEMALE
REF BY. : **DR. CYNTHIA ALEXANDER, MD, DGO.** LAB
044-44500500**BIOCHEMISTRY**

<u>TEST DONE</u>	<u>VALUE / RESULT</u>	<u>REF. RANGE</u>	<u>UNITS</u>
Glucose (F) (Plasma/Hexokinase)	88	70 - 110	mg/dL
Glucose (PP) (Plasma/Hexokinase)	96	UPTO 140	mg/dl

HEMATOLOGY

<u>TEST DONE</u>	<u>VALUE / RESULT</u>	<u>REF. RANGE</u>	<u>UNITS</u>
AUTOMATED Hemoglobin (Automated cell counter - Photometry)	9.3	12.0 - 15.0	gm/dL

** END OF REPORT **

DR. THULASI RAMAN. R
MD Dip.N.B(Path)
CONSULTANT PATHOLOGISTDR. PADMAVATHI
MD
CHIEF PATHOLOGISTDr. VIJAY SATISH KUMAR
MD
CONSULTANT PATHOLOGISTDR. JEYAKUMAR.M
MD
CONSULTANT BIOCHEMISTDR. PARTHIBAN.R
PhD
CONSULTANT MICROBIOLOGIST

* Kindly correlate clinically.

Quality is our Image
Page 1 of 1

ROYAPETTAH 197, Peters Road, Royapettah, Chennai - 14. 98414 79700, 98410 97778 Ph : 044-45 555 555	ANNA NAGAR AB-1 2nd Avenue, Anna Nagar, Chennai - 40. Ph : 044-44 100 100 98410 59900	NANGANALLUR 19, Medavakkam Main Road, Vanuvampet, Chennai - 91. Ph : 044-44 700 700 95510 71777	TAMBARAM 105, Mudichur Road, West Tambaram, Chennai - 45. Ph : 044-44 900 900 98419 49507	ASHOK NAGAR 84, 1st Avenue, Chennai - 83. Ph : 044-44 200 200 98410 46663	TIRUNELVELI 110, North Bye Pass Road, Vannarpettai, Tirunelveli - 03. Ph : 0462 - 40 40000 72990 70008
--	--	--	--	--	---

www.bharatscans.com

GE MAC1200 ST
Female

MRS. JENITHA.M, ECG, BHARAT SCANS

HR 87 bpm

AGE: 39

Measurement Results:

QRS : 86 ms
QT/QTcB : 384 / 462 ms
PR : 150 ms
P : 88 ms
RR/PP : 680 / 685 ms
P/QRS/T : 64 / 66 / 43 degrees

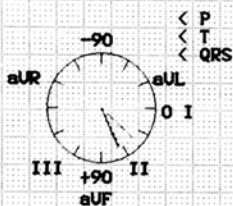

Interpretation:

12SL - Interpretation:

Sinus rhythm with frequent Premature ventricular complexes
Otherwise normal ECG

Unconfirmed report.



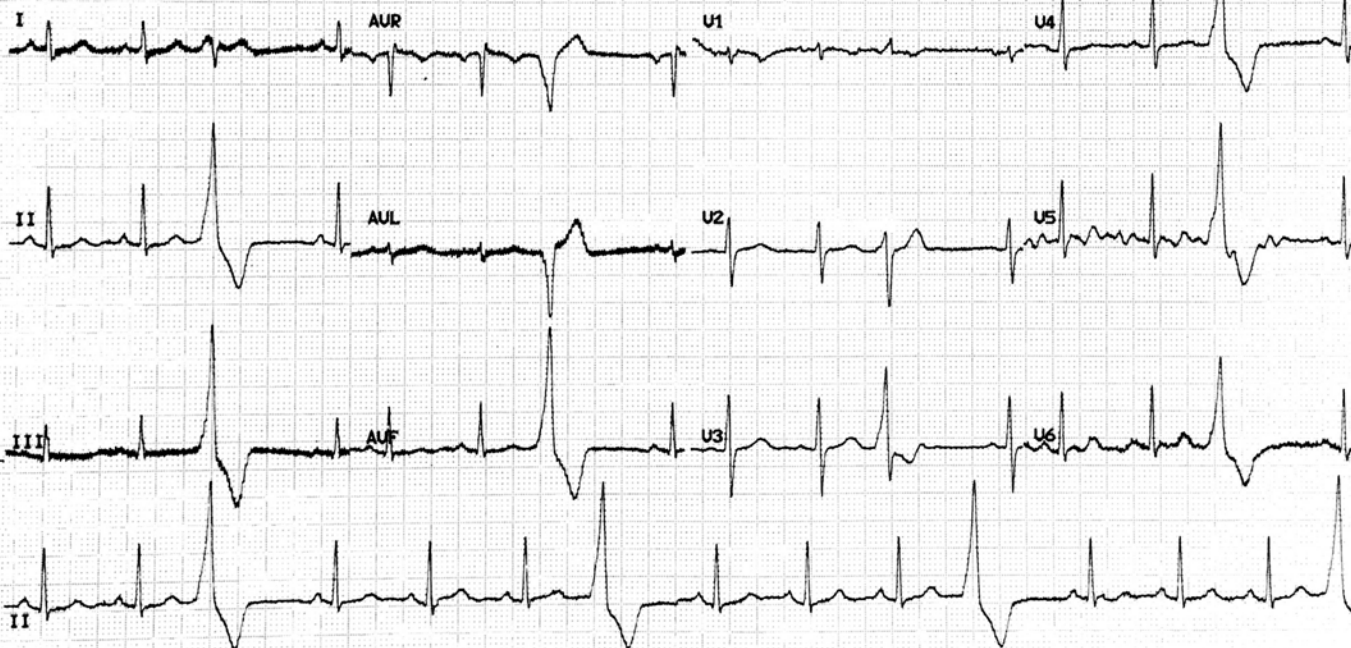

**BHARAT SCANS**

Innovation at work

MRS. JENITHA. M [F/39 Years]

ID.NO: BS / CR / NAN / 1516024818

Ref. By: **DR. CYNTHIA ALEXANDER, MD, DGO.**

Date: Thursday, November 10, 2016

DIGITAL X-RAY - CHEST – PA VIEW

Bilateral lung fields appear clear.

Cardiac silhouette and cardiothoracic ratio appear normal.

Costophrenic angles appear normal on both sides.

Domes of the diaphragm appear normal.

Underlying soft tissue shadows appear normal.

IMPRESSION

- **X-ray chest shows no significant abnormality.**

DR. R. EMMANUEL, M.D. R.D., M.B.A. (TM),
FELLOW IN ONCO RADIOLOGY
Managing Director & Chief consultant
9841049507

DR. BEULA EMMANUEL, DMRD, DNB
Consultant Radiologist
9840949507

V. Tamy
Dr. V. TAMILARASAN M.D. R.D.,
Consultant Radiologist
8883064062

Technologist: Priya

Typed by : Kuralarasi.K

Quality is our Image

Corp. off: **ROYAPETTAH**
197, Peters Road,
Royapettah, Chennai - 14.
98414 79700, 98410 97778
Ph : 044-45 555 555

ANNA NAGAR
AB-1 2nd Avenue,
Anna Nagar, Chennai - 40.
Ph : 044-44 100 100
98410 59900

NANGANALLUR
19, Medavakkam Main Road,
Vanuvampet, Chennai - 91.
Ph : 044-44 700 700
95510 71777

TAMBARAM
105, Mudichur Road,
West Tambaram, Chennai - 45.
Ph : 044-44 900 900
98419 49507

ASHOK NAGAR
84, 1st Avenue,
Chennai - 83.
Ph : 044-44 200 200
98410 46663

TIRUNELVELI
110, North Bye Pass Road,
Vannarpettai, Tirunelveli - 03.
Ph : 0462 - 40 40000
72990 70008

www.bharatsscans.com

DISCHARGE SUMMARY

NAME : MRS. JENITA.M

AGE/SEX : 39/F

PHID : UHID-4033

IP NO : 1182

ADDRESS : NO.7, 2ND CROSS, KANNAN NAGAR,,
MADIPAKKAM,,
CHENNAI, 600091.

ROOM : 16

MOBILE : 7598287414

D.O.A: 14-11-2016

D.O.S: 14-11-2016

D.O.D: 15-11-2016

DIAGNOSIS

Gr3P2L2, H/O 45DAYS AMENORRHEA

CONSULTANT:

DR. V. KALAVATHY MD., DGO.,

PROCEDURE DONE

MTP WITH LAP T/L

COMPLAINTS

The above 39years female patient came with H/O 7weeks amenorrhea. Now admitted for medical termination of pregnancy with lap sterilization. No c/o abdominal pain. No c/o bleeding or discharge PV.

HISTORY

PAST HISTORY:

- No known comorbidities
- Nil surgical History
- No known drug Allergies

MENSTRUATION HISTORY

LMD: 1.10.2016

OBSTETRIC HISTORY

G5P2L2A2

EXAMINATION

GENERAL

Patient conscious, oriented, afebrile, No pedal edema, No Lymphadenopathy, No clubbing, No cyanosis

VITALS

Temperature(F): 98.4°F, Respiratory Rate(/min): 20/mt, Blood Pressure (mm Hg): 140/90mmHg

SYSTEMIC

CVS: S1S2(+), RS: NVBS, CNS: NFND, PA: Soft

INVESTIGATIONS

Reports enclosed

SURGERY/OPERATION NOTES

14.11.2016 MTP WITH LAP T/L DONE

Surgeon : Dr. Naveen Alexander MS.,

: Dr. V. KalavathyMD.,DGO.,

Anaesthetist : Dr. Kailash MD.,DNB.,

Procedure: Under short GA, S/E cervix hypertrophied. Cervix ↓ uterus AV 6weeks FF. MR with check curettage done. Scope introduced through 2 ports. Uterus normal size. Both tubes odernatous. Both ovaries normal. Bilateral tubal cauterization and tubectomy done.

CONDITION ON DISCHARGE

Patient conscious, oriented, afebrile

CVS - S1S2(+)

RS - NVBS

BP - 110/70mmHg

PR - 84/mt

ADVICE

- To continue the prescribed medicines
- To review with DR. V. KALAVATHY MD.,DGO.,
- In case of any emergency please contact DR. V. KALAVATHY contact No 9840293661 (or) 044 - 26413445, 26413446

For PADMA CLINIC & NURSING HOME


Medical Officer

PADMA CLINIC & NURSING HOME

Old # 752 & 753, New # 432 & 434 POONAMALLEE HIGH ROAD, CHENNAI - 600 010.
© 2641 3445, 2641 3446, 2641 1168 Fax : 2642 6766 Email : padmaclinic2010@gmail.com / gireesh_md@hotmail.com

IP NO: 1182

BILL NO: IP1617-1349

CONSULTANT: DR. KALAVATHY MD., DGO

DATE: 15-11-2016 10:29AM

NAME: MRS. JENITA.M

ID: UHID-4033

AGE: 39

SEX: F MOBILE: 7598287414

PAYMENT TYPE: CARD

CARD HOLDER:

BANK:

CARD NO: * BATCH:

D.O.A: 14-11-2016 14:30

D.O.S: 14-11-2016

D.O.D: 15-11-2016 09:30

PARTICULARS	QTY	AMOUNT (RS)	TOTAL(RS)
ROOM CHARGE (#16)			
BED CHARGES	1	1750.00	1750.00
NURSING CARE	1	500.00	500.00
OTHERS			
REGISTRATION FEES	1	100.00	100.00
MEDICAL RECORD CHARGE	1	100.00	100.00
THEATER CHARGE	1	6500.00	6500.00
MONITOR, OXYGEN & PULSEOXYMER (THEATER)	1	1000.00	1000.00
CONSULTATION			
DR. NAVEEN ALEXANDER(LAPAROSCOPIC SURGEON)	1	11000.00	11000.00
DR. KALAVATHY(GYNECOLOGIST AND OBSTETRICAL)	1	8300.00	8300.00
DR. KAILASH(ANESTHESIOLOGIST)	1	4400.00	4400.00

TOTAL: 33650.00

AMOUNT RECEIVABLE: 33650.00

AMOUNT RECEIVED: 33650.00

AMOUNT (IN WORDS): RUPEES THIRTY-THREE THOUSAND SIX HUNDRED AND FIFTY ONLY

PAID BY CARD



RECEIVED

Authorised Signatory



**Padma Clinic &
Nursing Home**
ISO 9001 - 2008 CERTIFIED

Old # 753, New # 432, Poonamallee High Road,
Kilpauk, Chennai - 600 010.
Ph: 2641 3445, 2641 3446. Fax: 044- 2642 6766.
Email: padmaclinic2010@gmail.com

15/11/16. MRS. M. JENITA. 39/female

Tab. Tarim 'O' 200mg

1 - 0 - 1 x 3 days

Tab. Combiflam

1 - 0 - 1 x 3 days

Tab Pan HONG B/F

1 - 0 - 1 x 3 days

Ref by: DR: Lyrthia Alexander MD